THE SMILE AS THE FRAME OF THE FACE: THE ROLE OF TEETH IN FACIAL AESTHETICS



Dr. Chanaka Dissanayake
BDS (Sri Lanka), MD Restorative Dentistry (Colombo)
Consultant in Restorative Dentistry
Faculty of Medicine- KDU

DENTAL COMPONENT IN FACIAL AESTHETICS

DENTAL COMPONENT IN FACIAL AESTHETICS

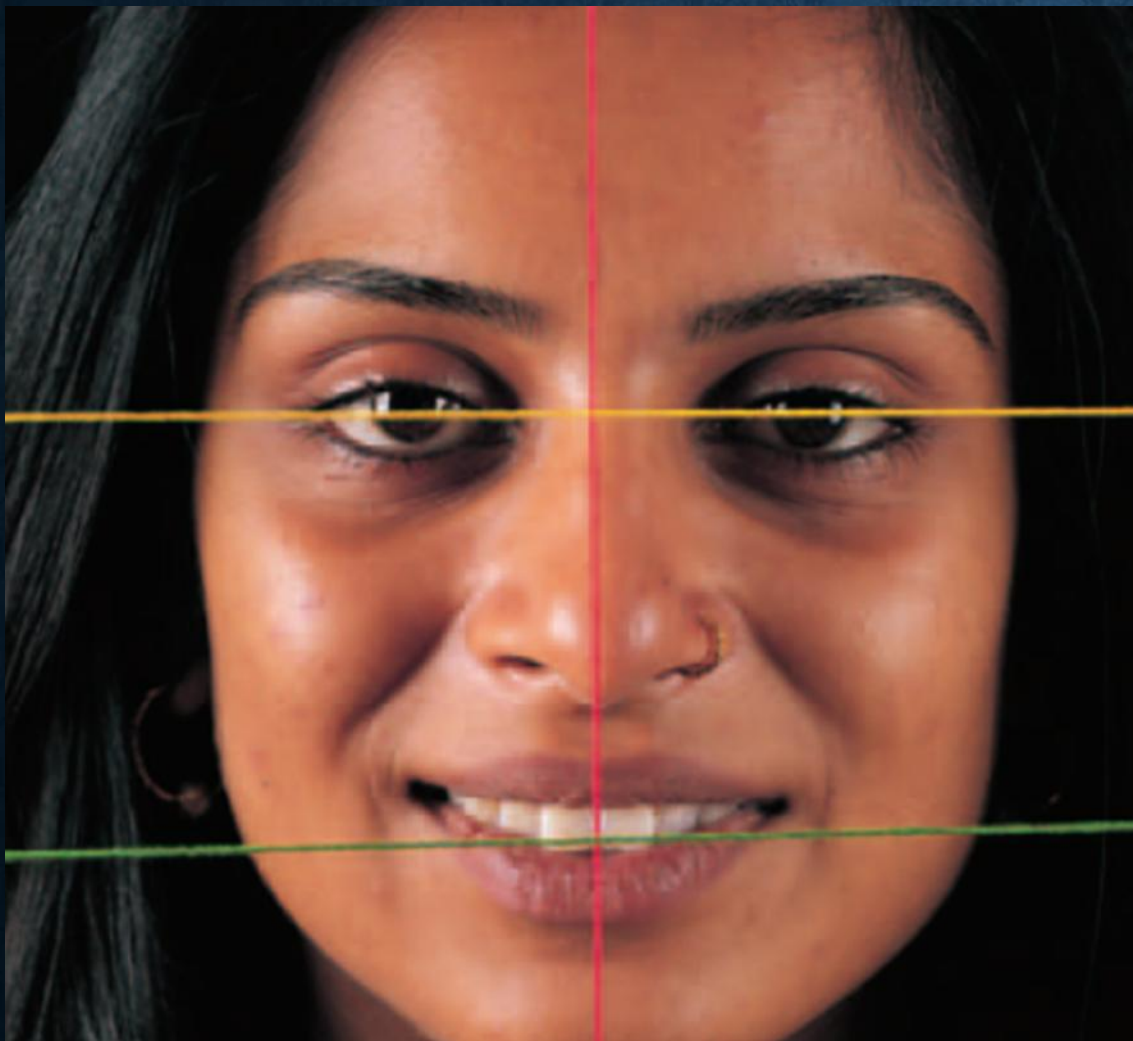

DENTAL AESTHETICS





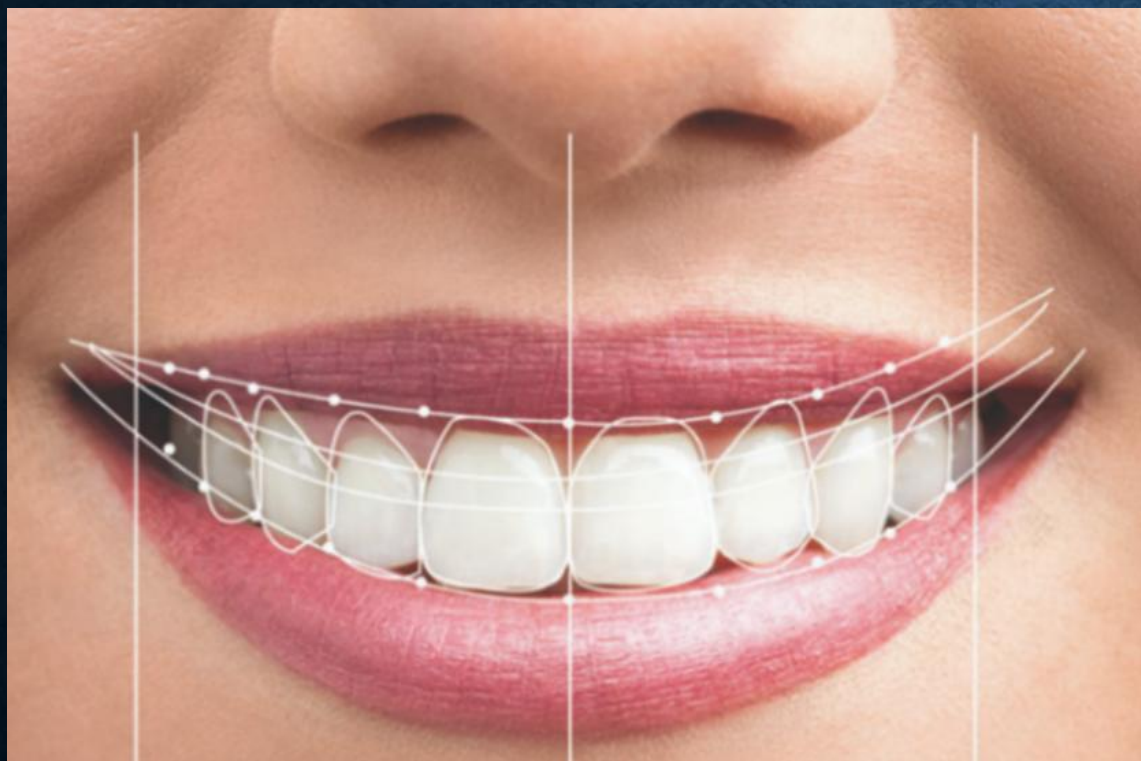

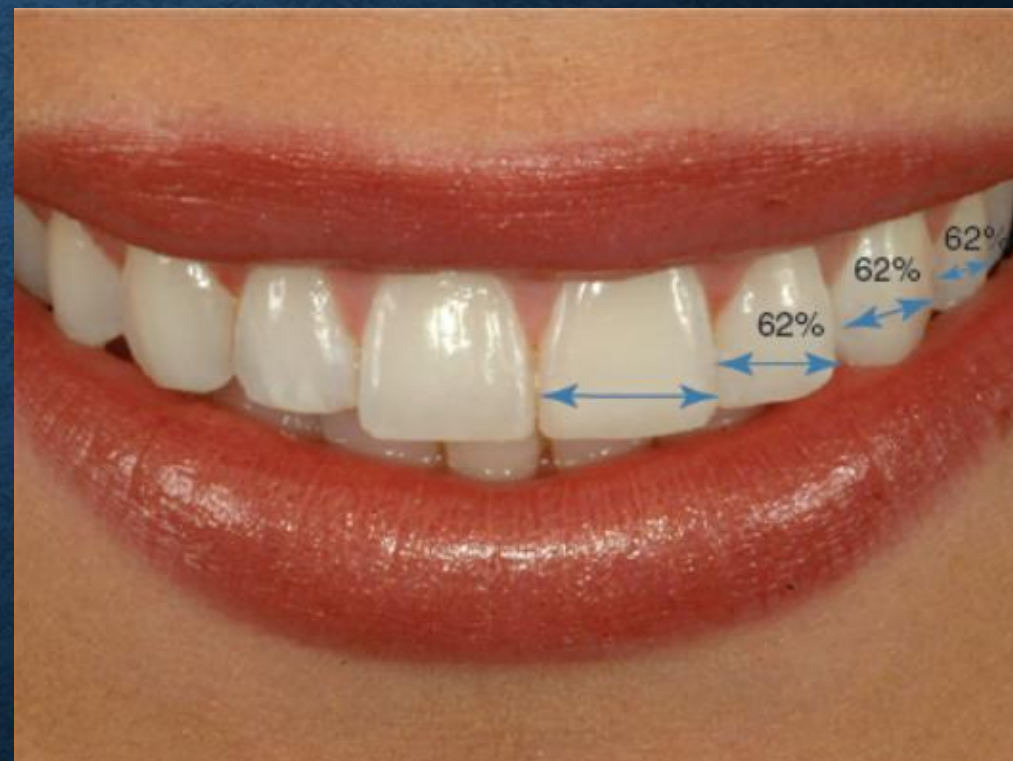

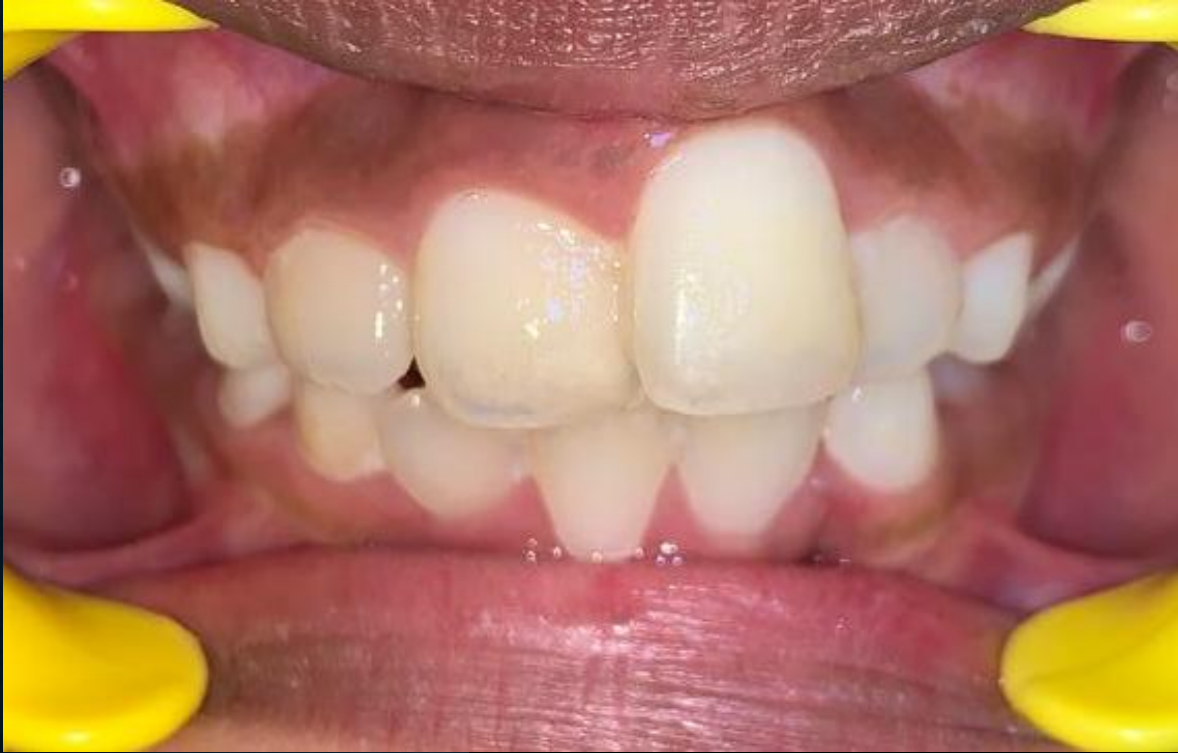

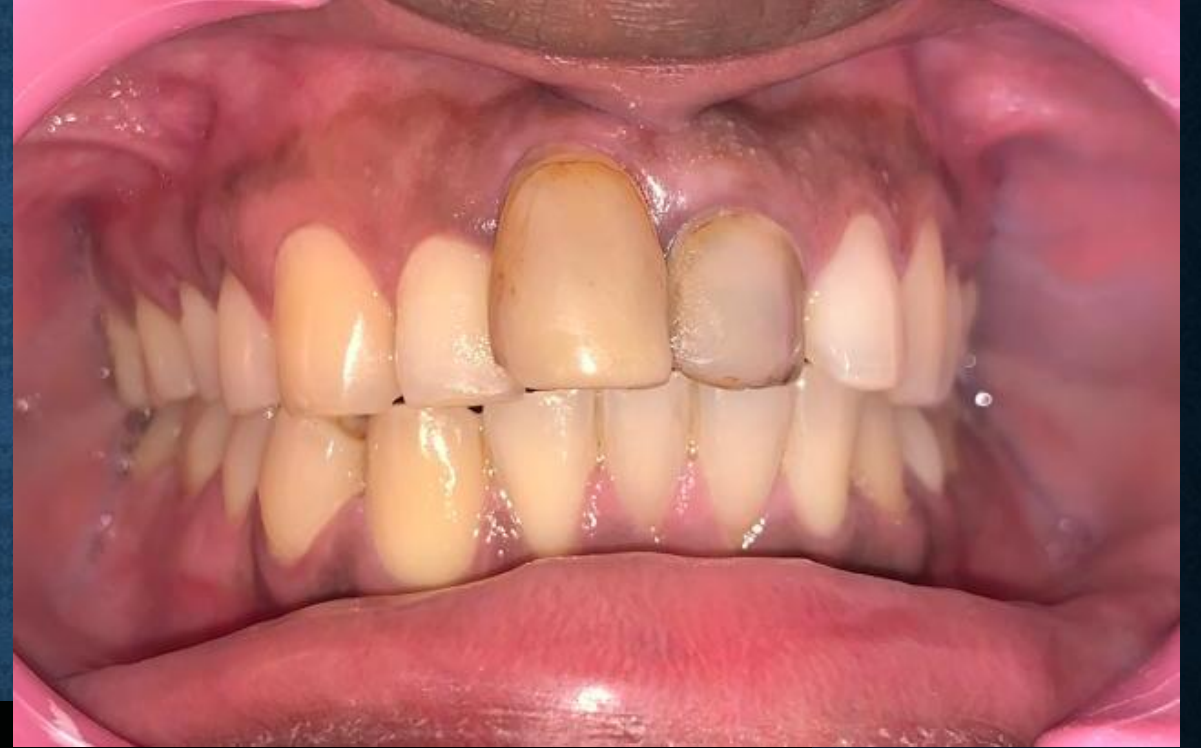

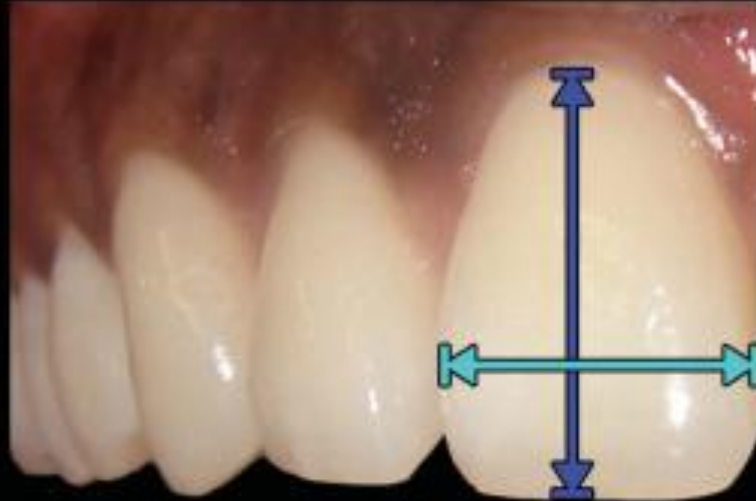

$$\frac{W}{H} = 0.75 - 0.8$$

GRADATION





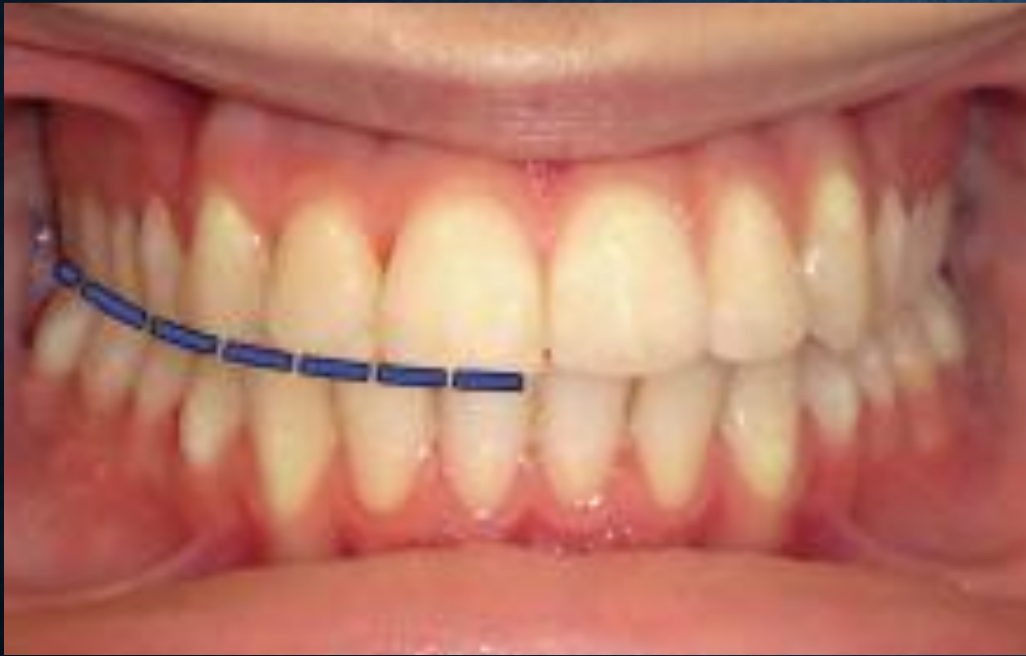

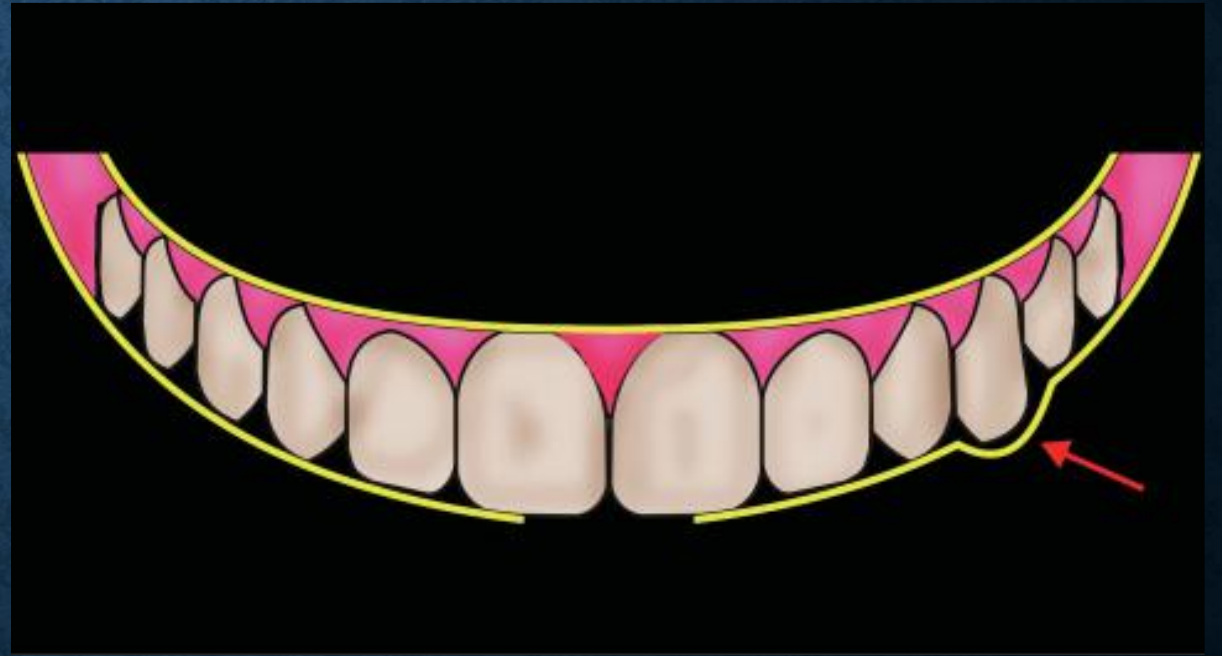

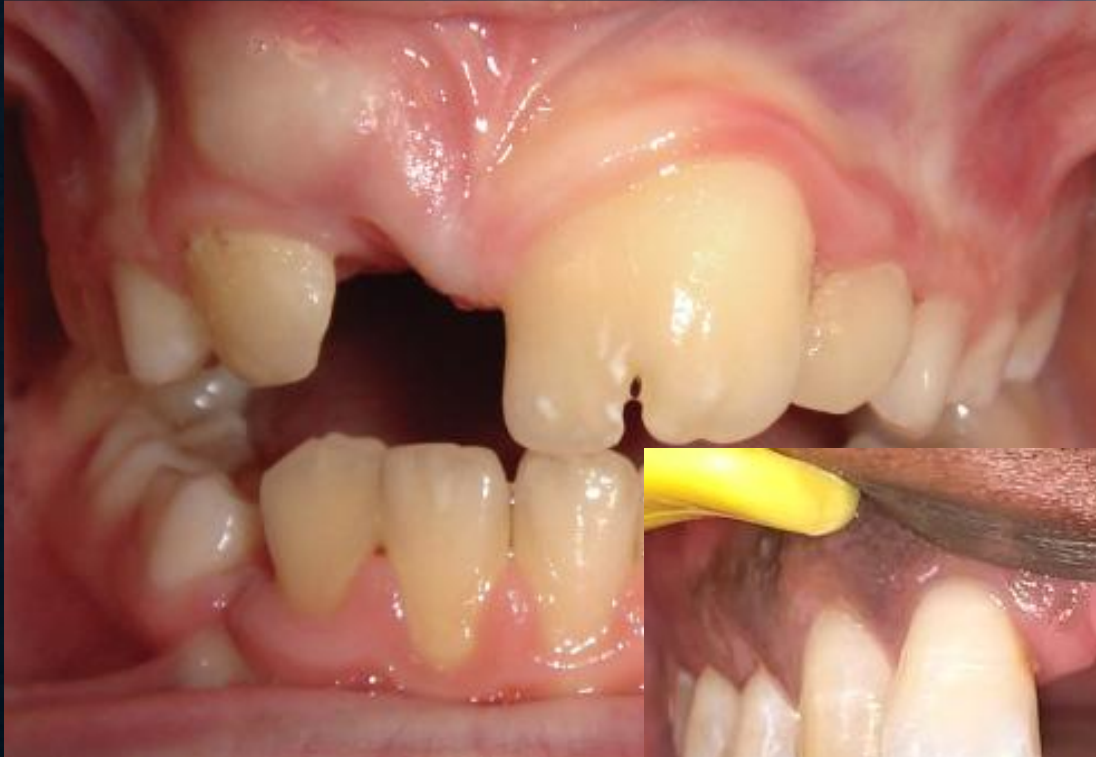

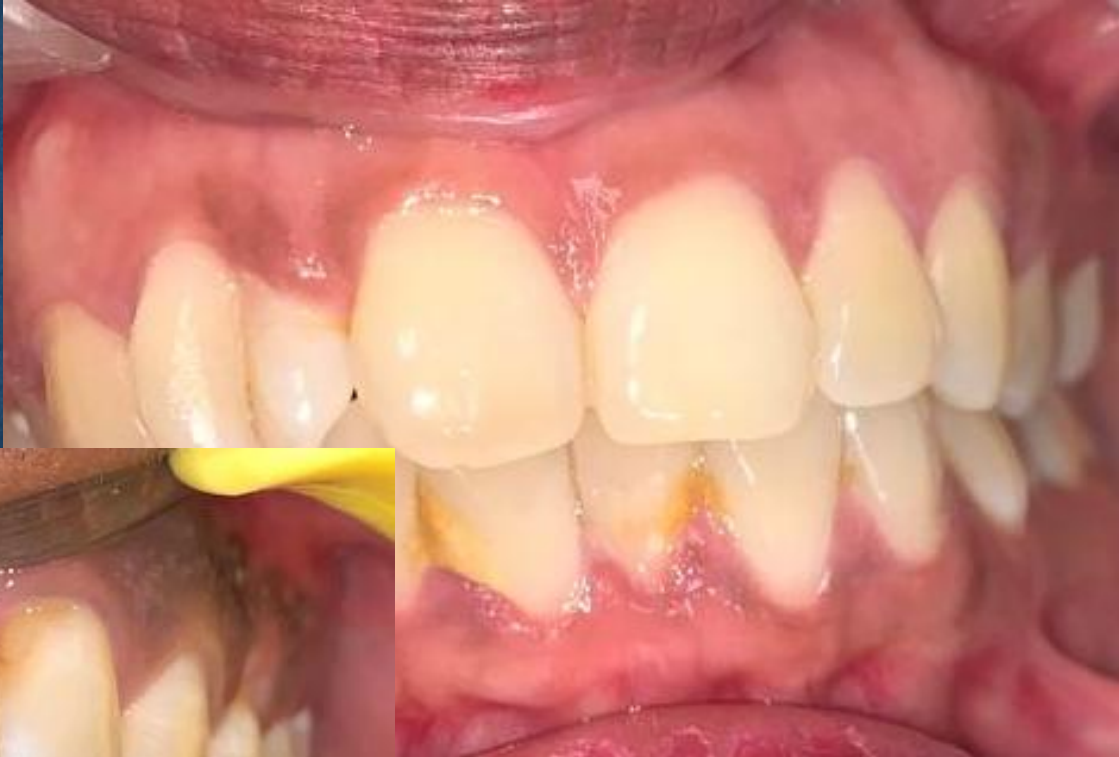

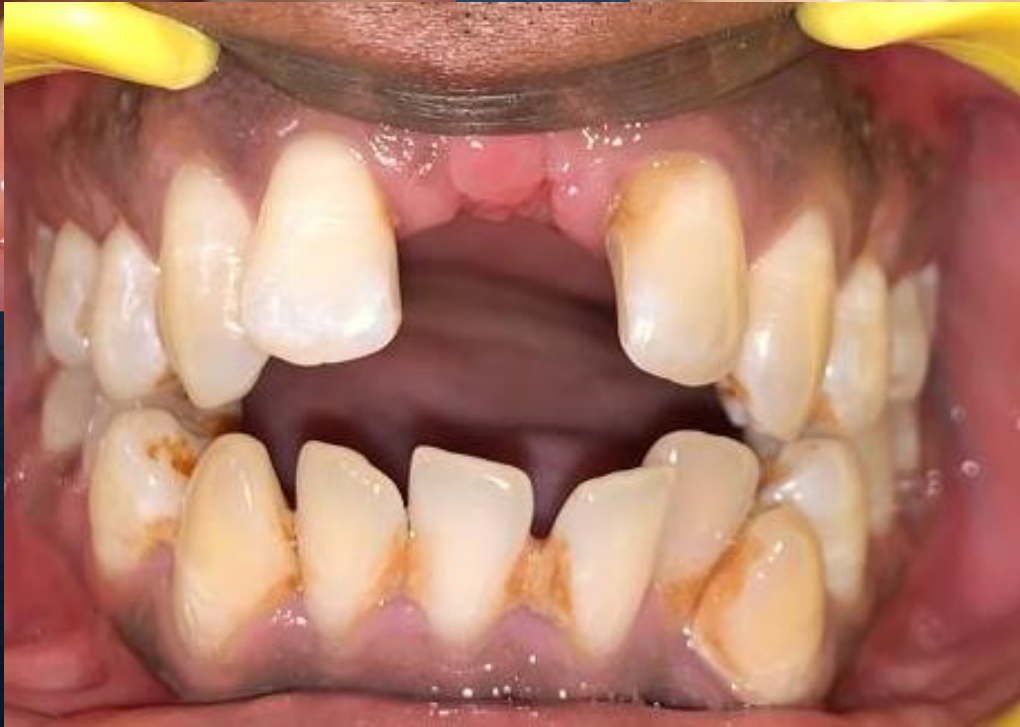

GINGIVAL AESTHETICS



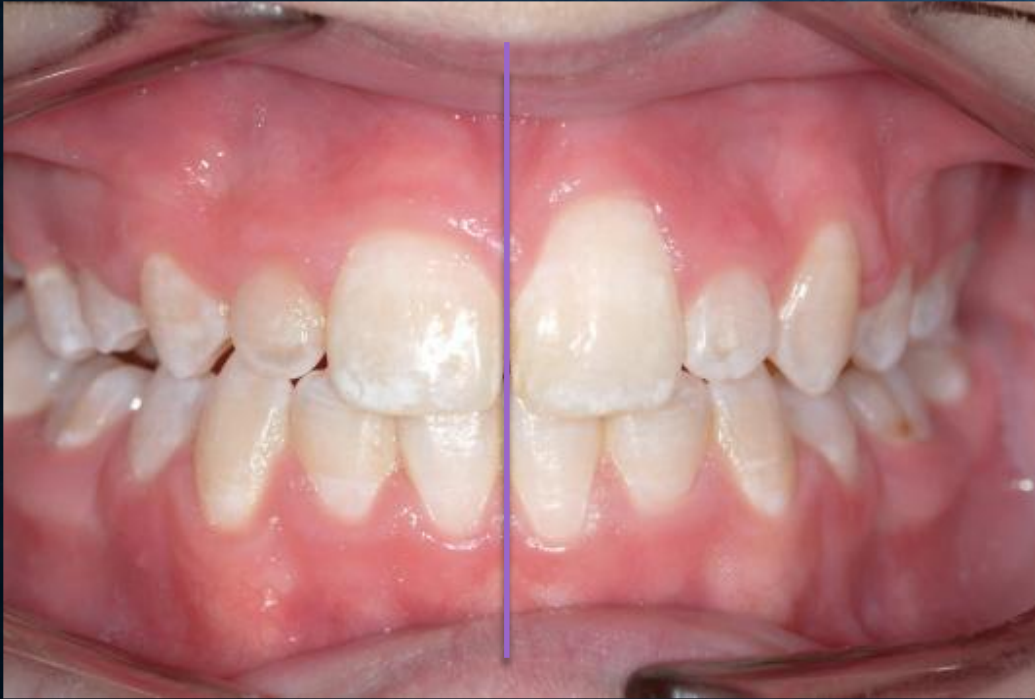

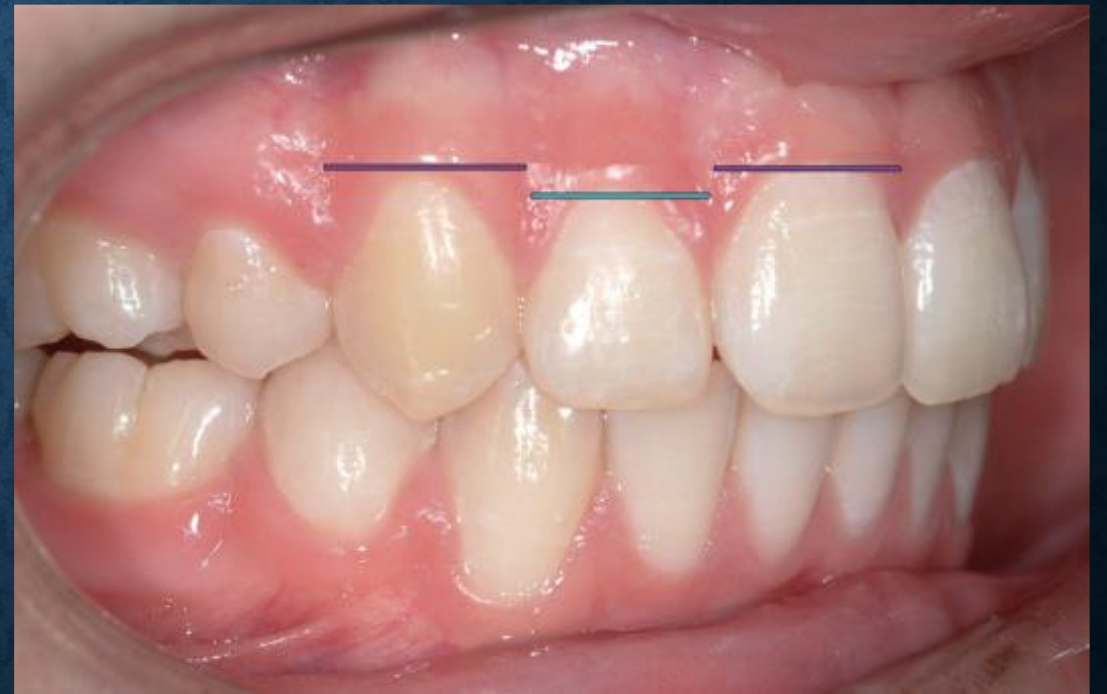

GINGIVAL DESCREPANCIES



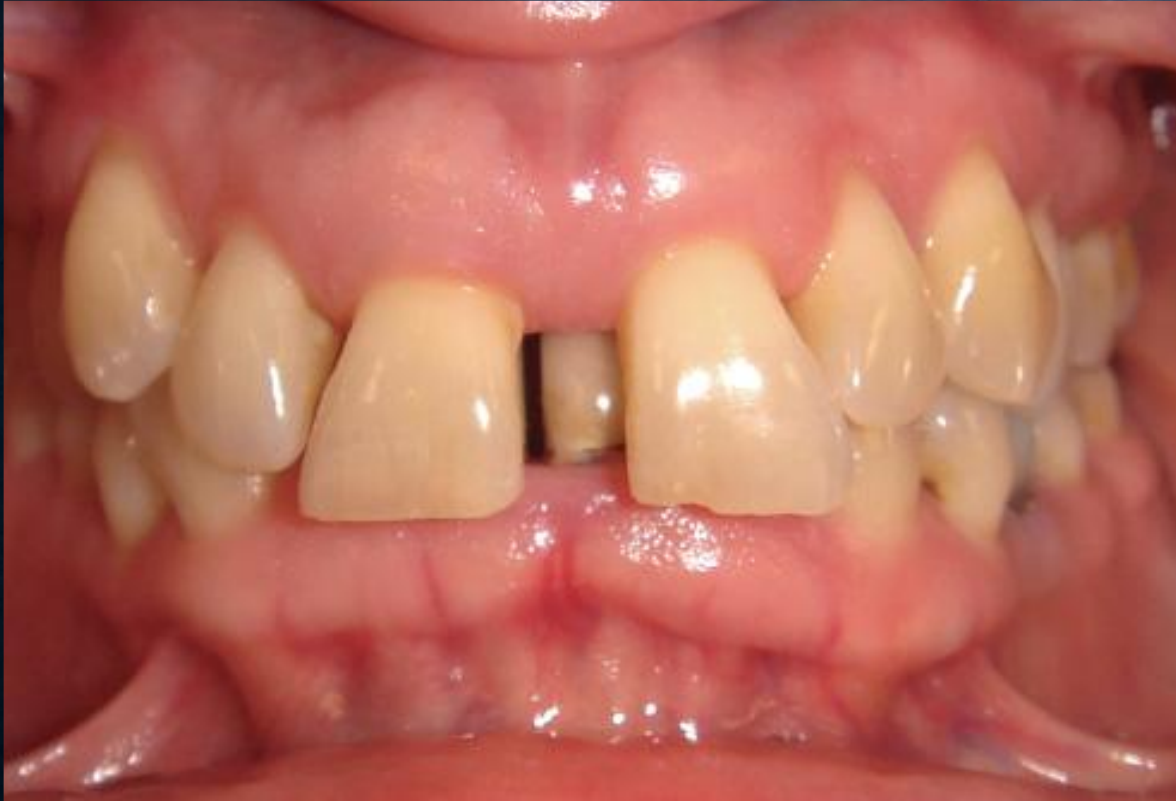

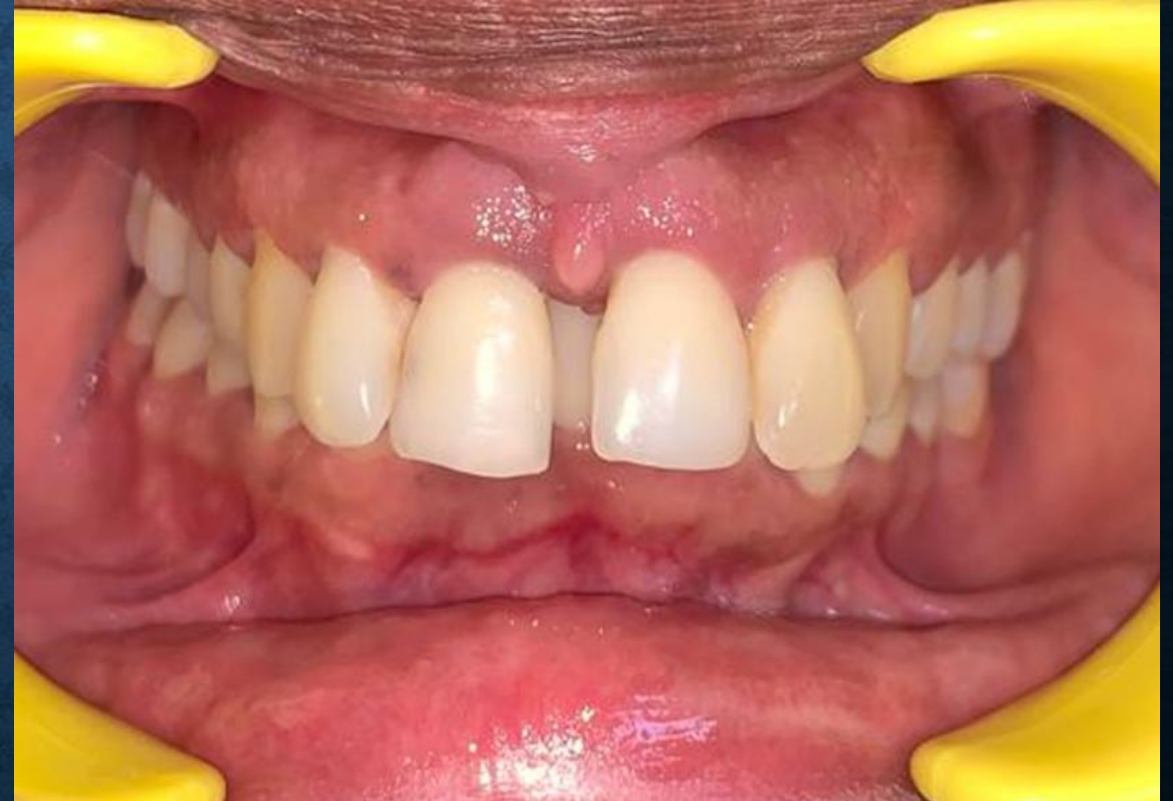

ROLE OF RESTORATIVE DENTIST ON RESTORING THE TEETH AND SUPPORTING STRUCTURES, WHICH CAN CONTRIBUTE TO THE OVERALL BALANCE AND SYMMETRY OF THE FACE

- ❖ Restoring Missing or Damaged Teeth
- ❖ Veneers and Crowns for Aesthetic Adjustment
- ❖ Perioplastic surgeries
- ❖ Correcting Bite and Occlusion Issues
- ❖ Restoring Jaw Function and Structure
- ❖ Prosthetic Solutions
- ❖ Collaboration with Other Specialists



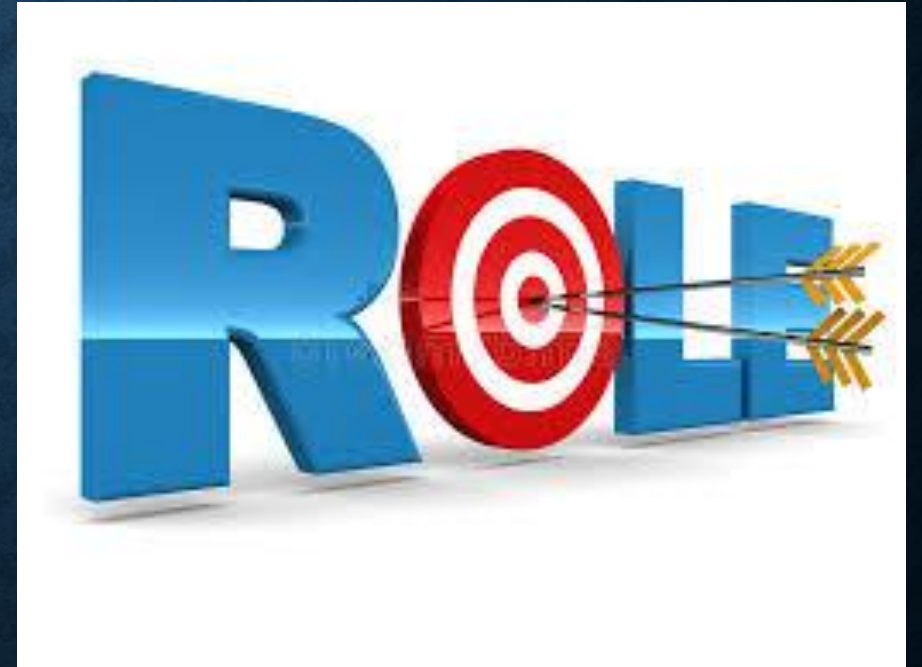

DIGITAL SMILE DESIGN















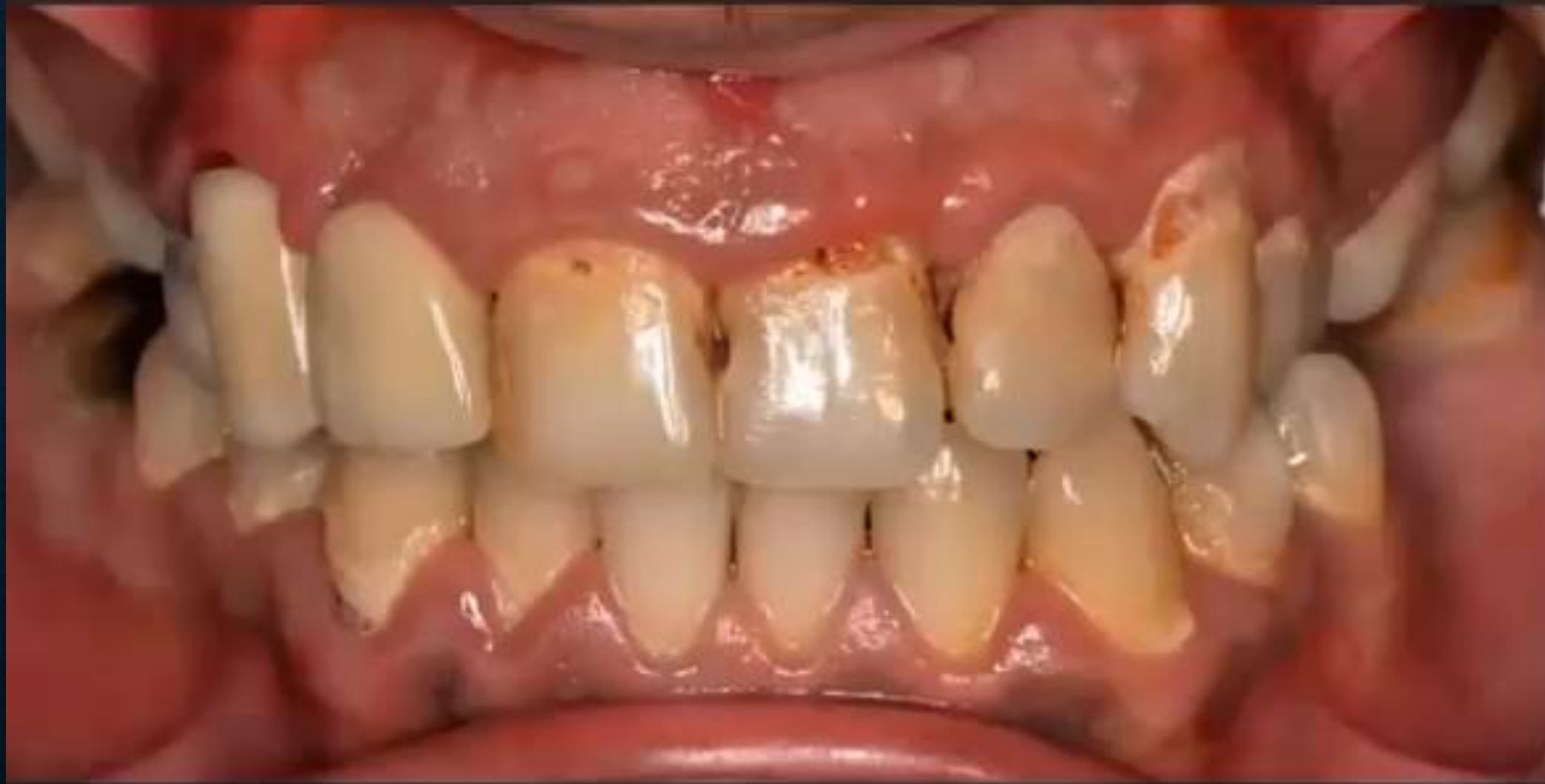

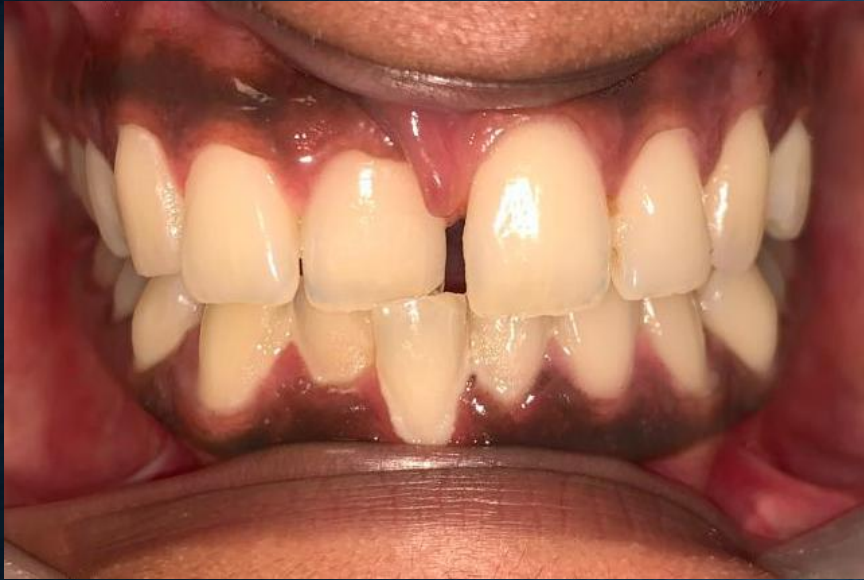

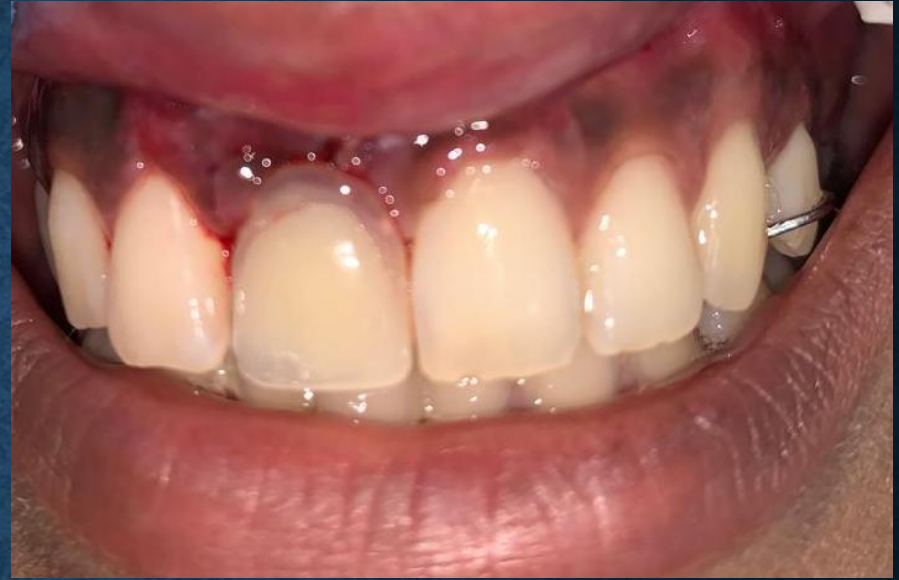

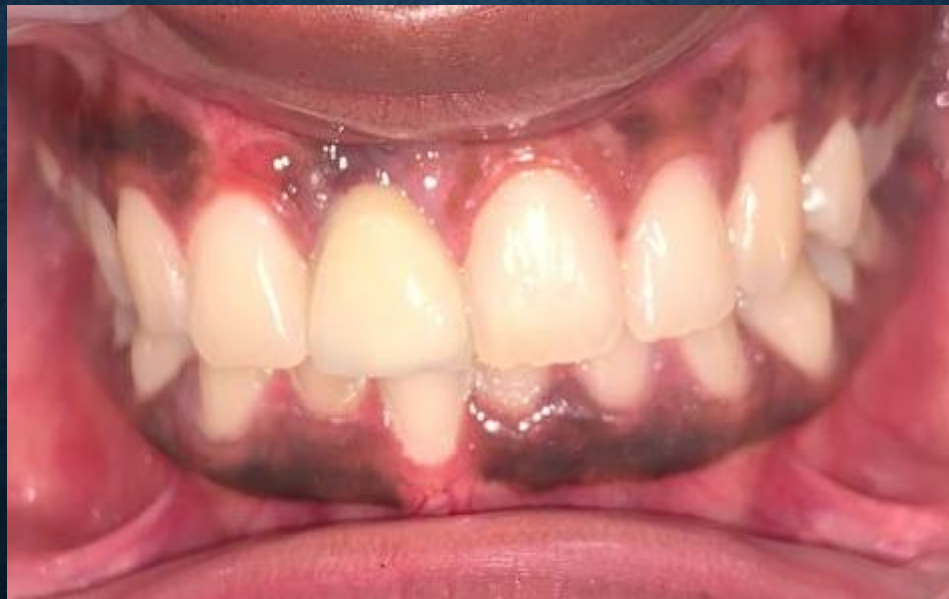

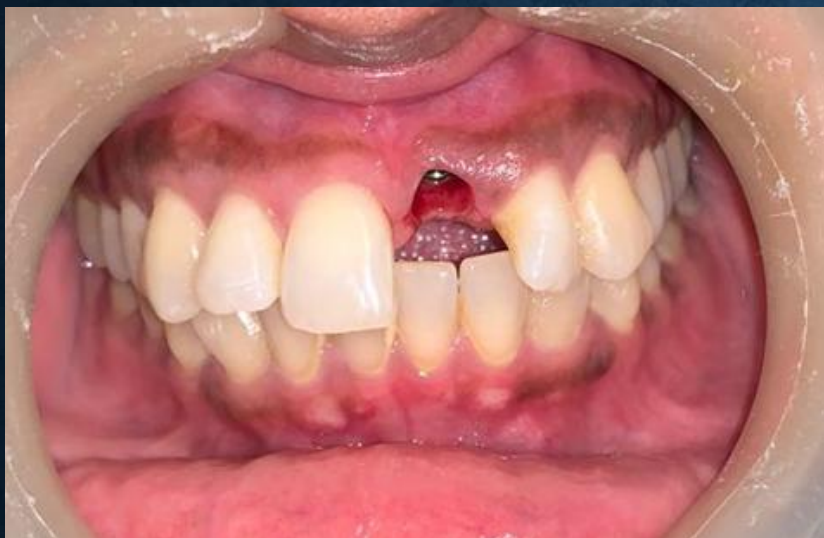

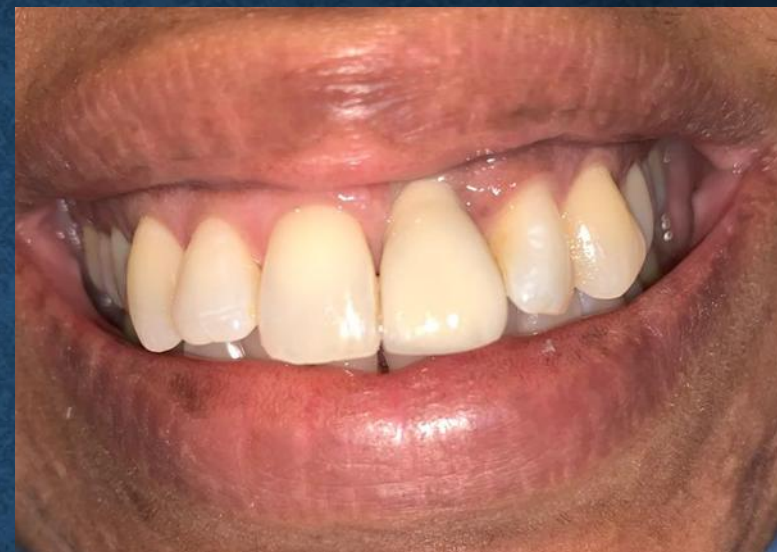

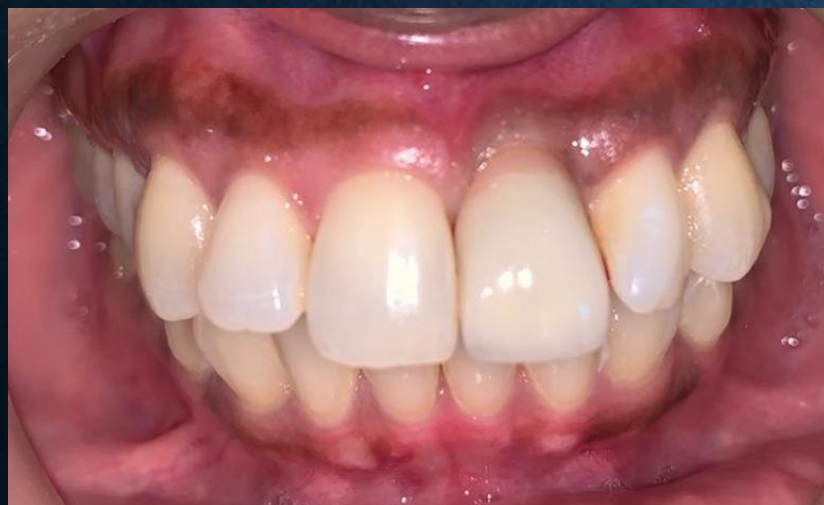

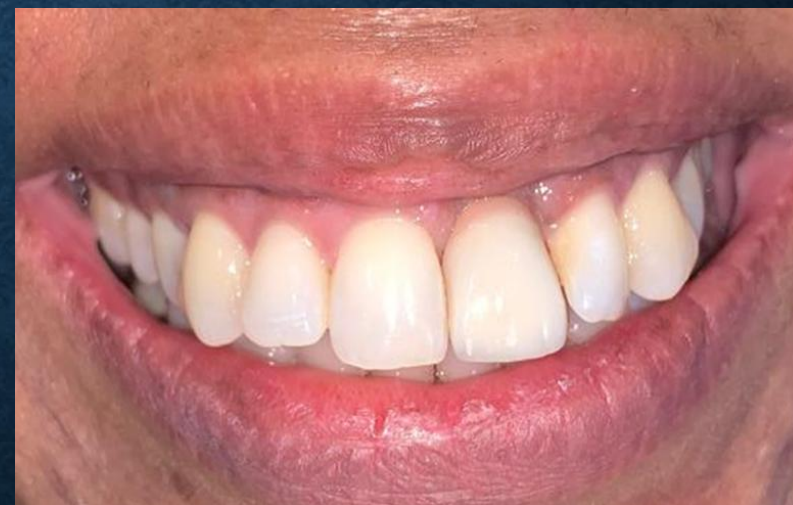

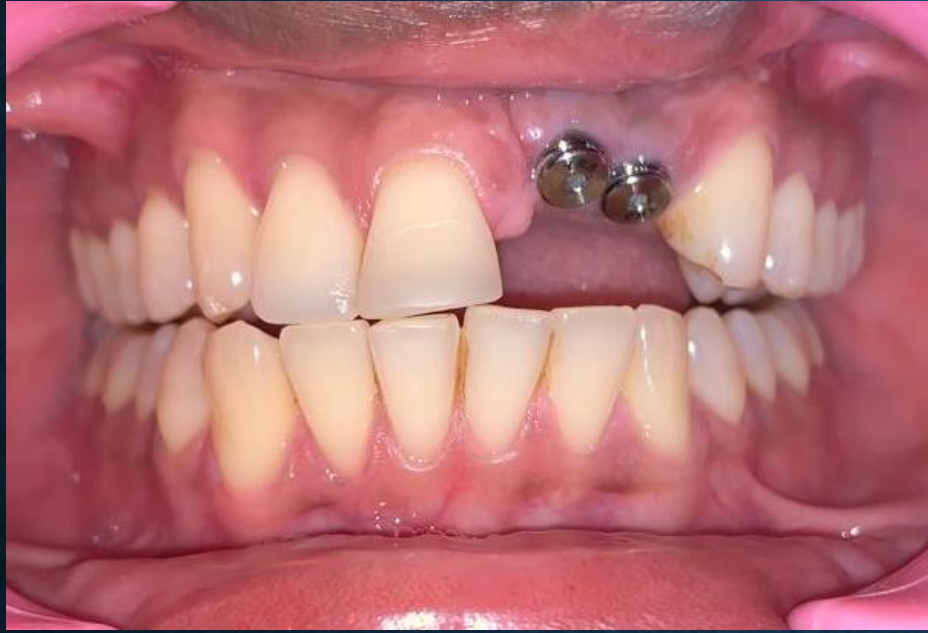

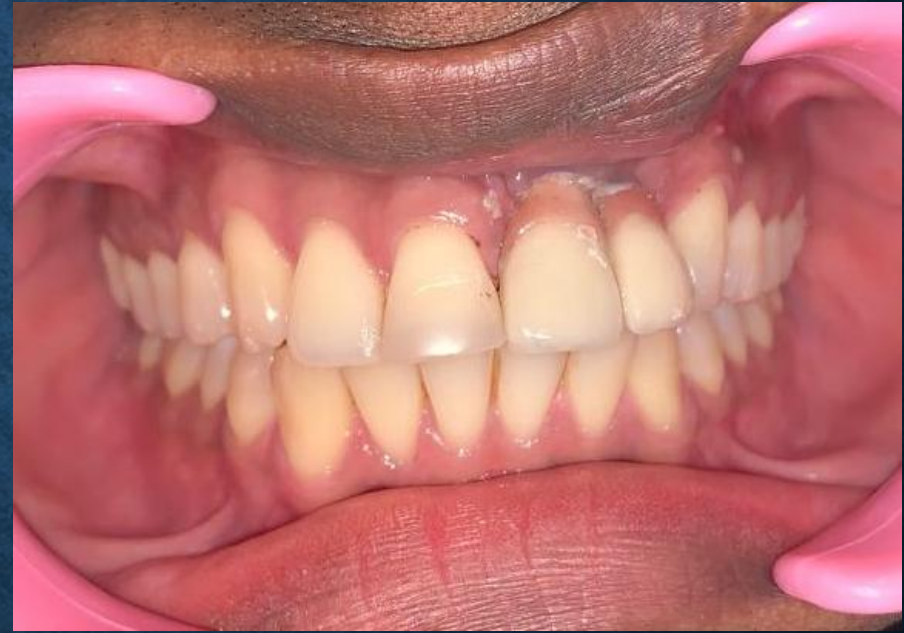

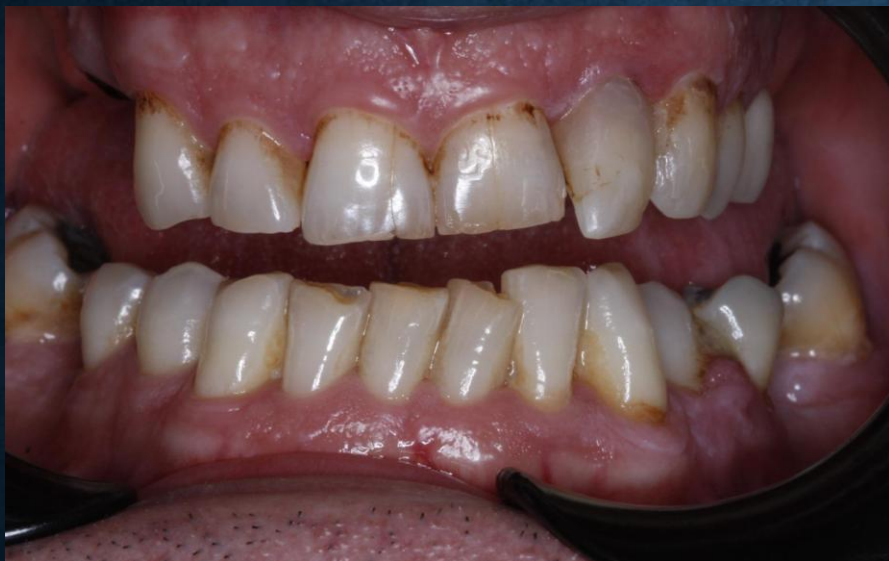

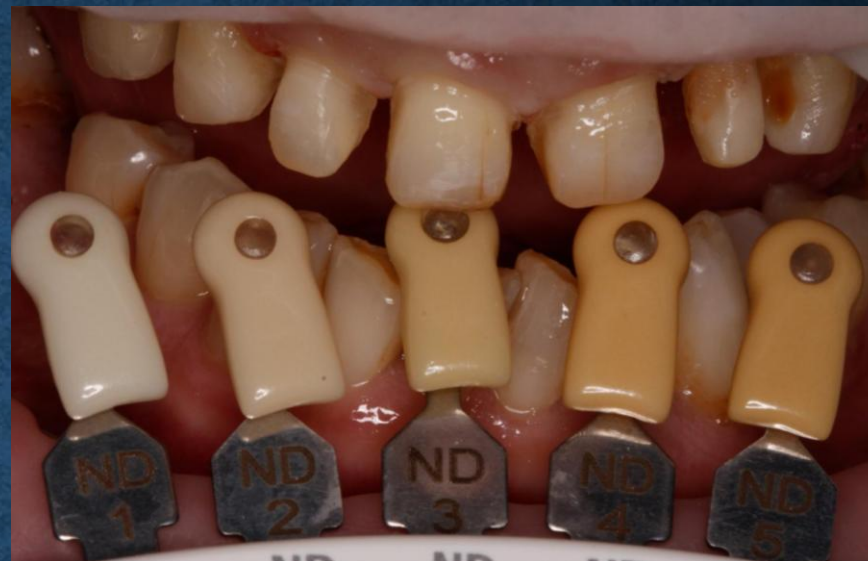

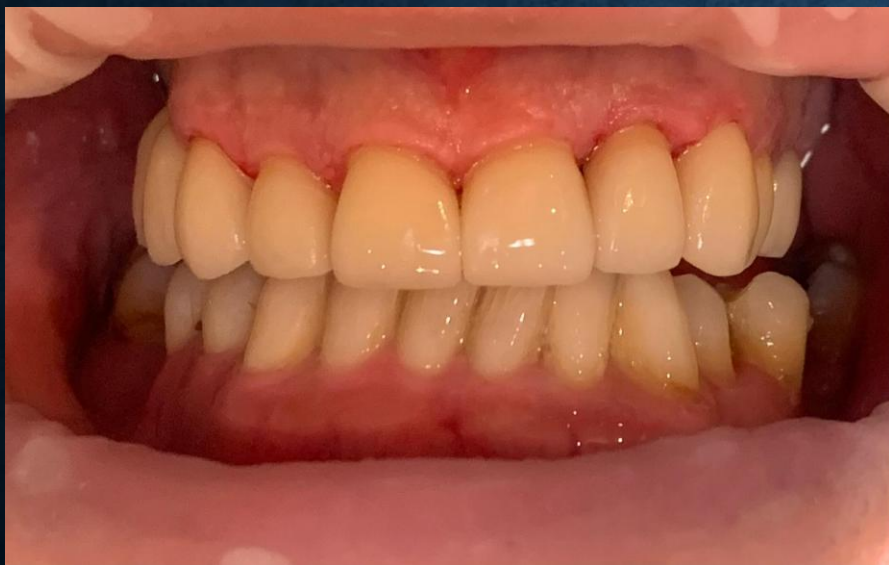

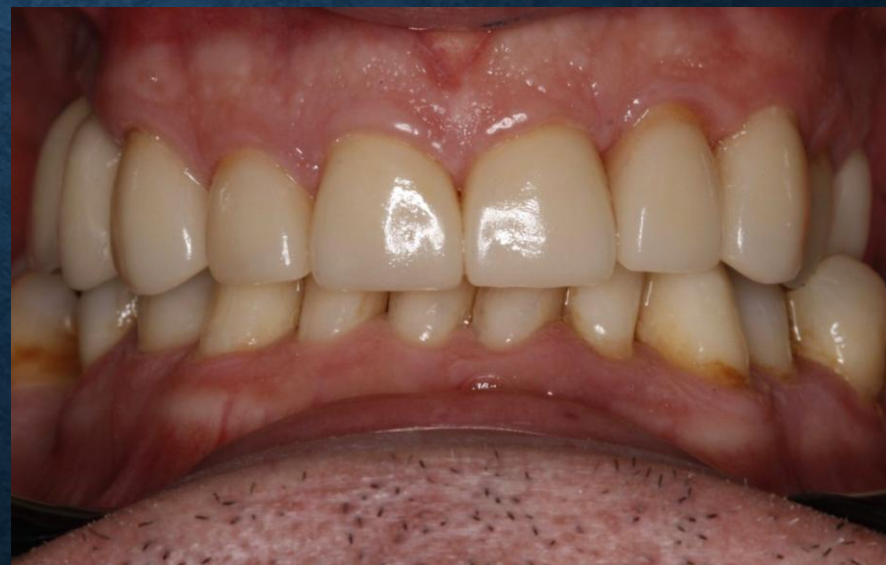

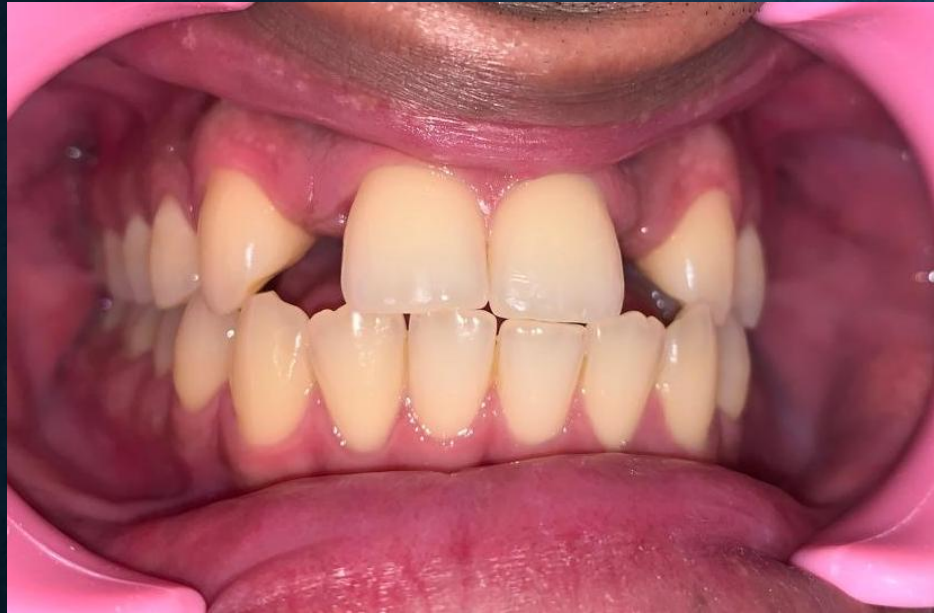

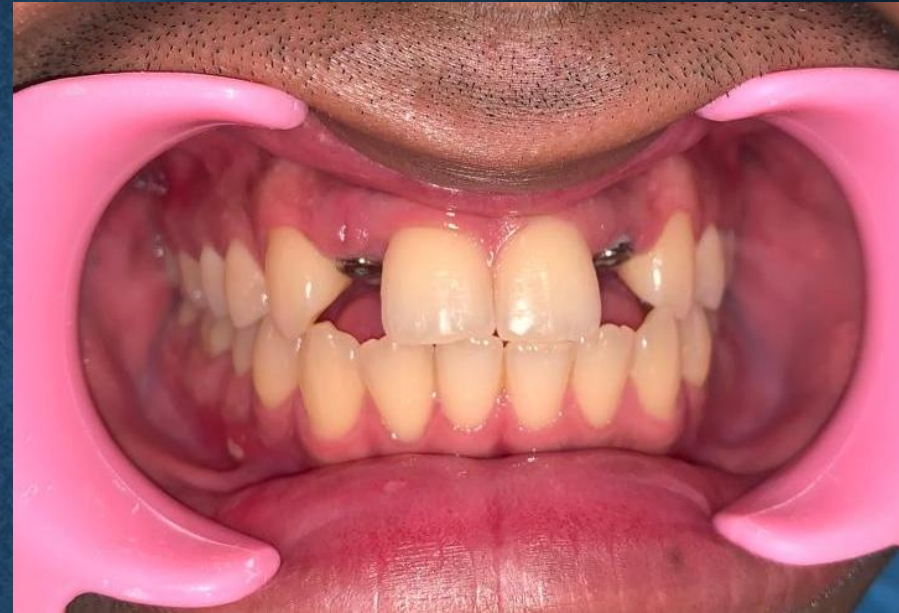

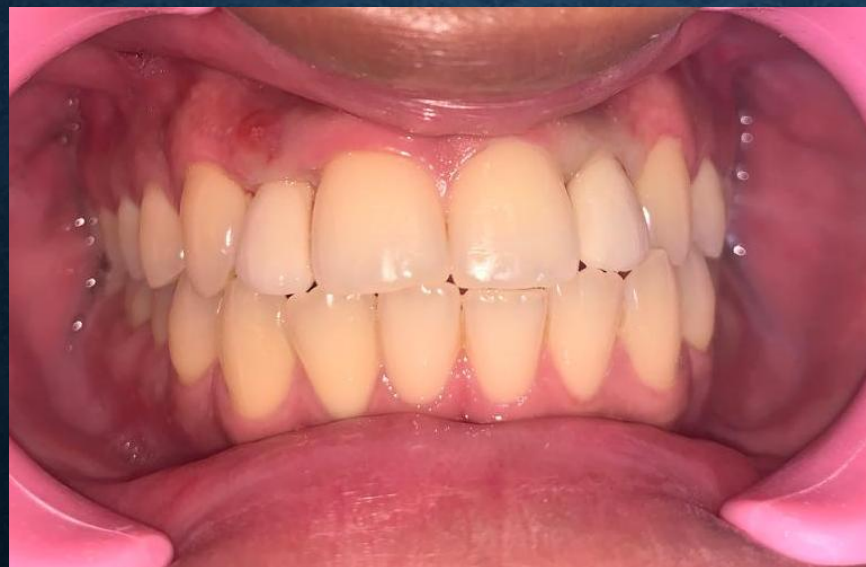

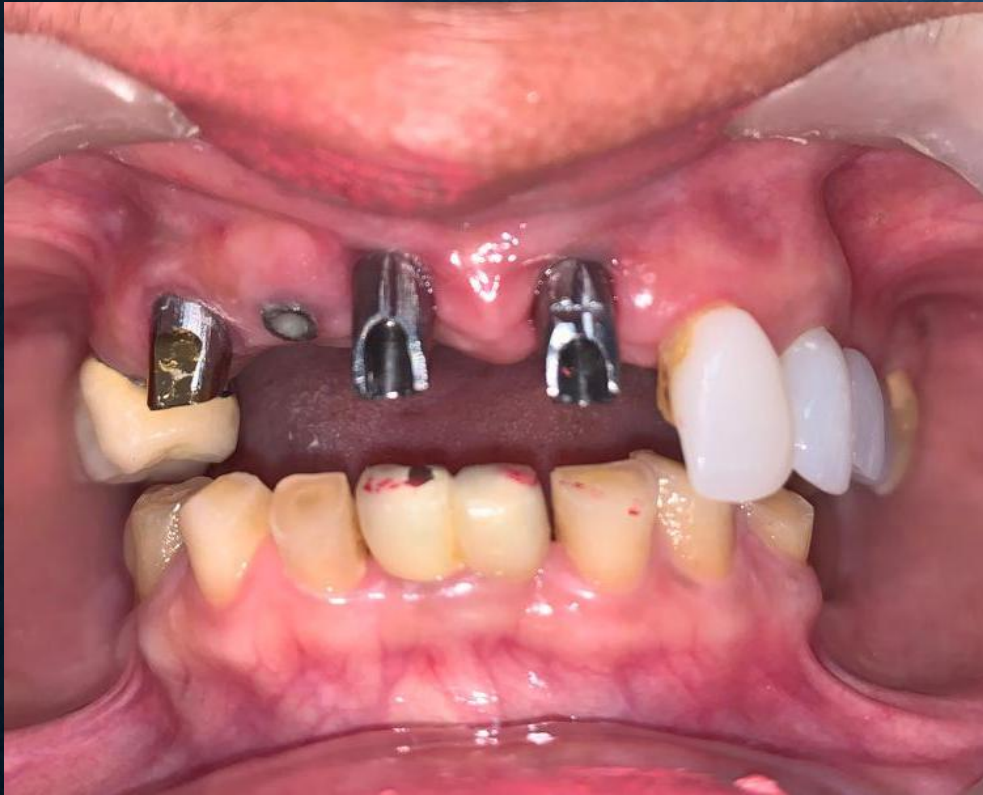

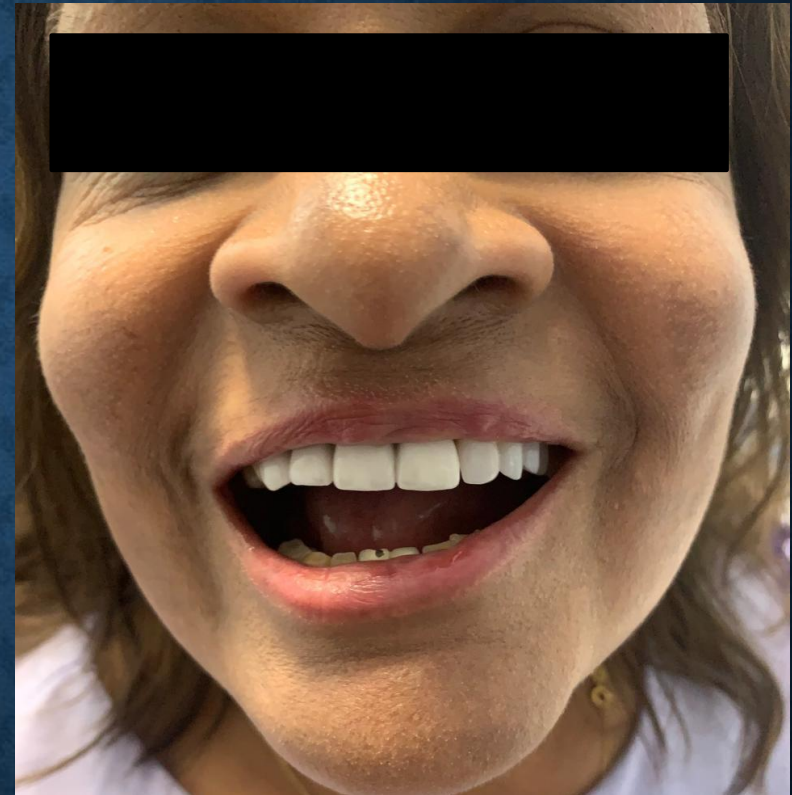

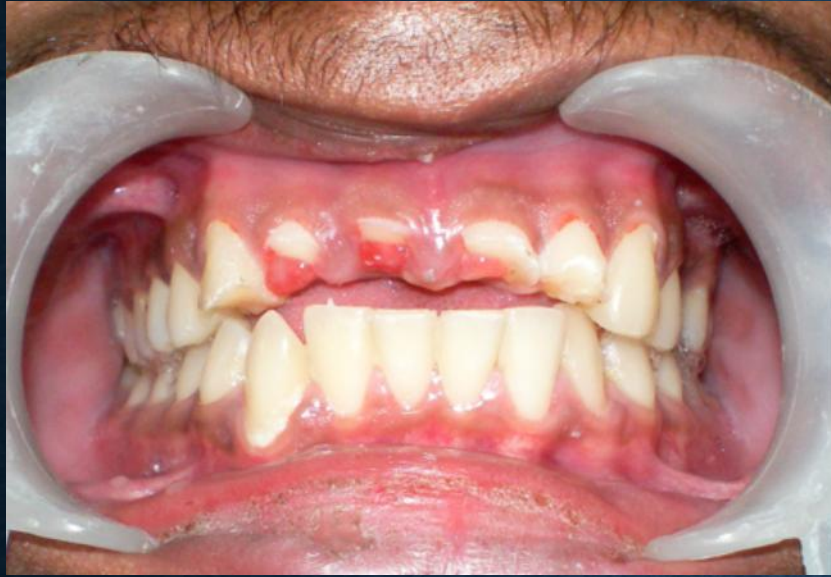

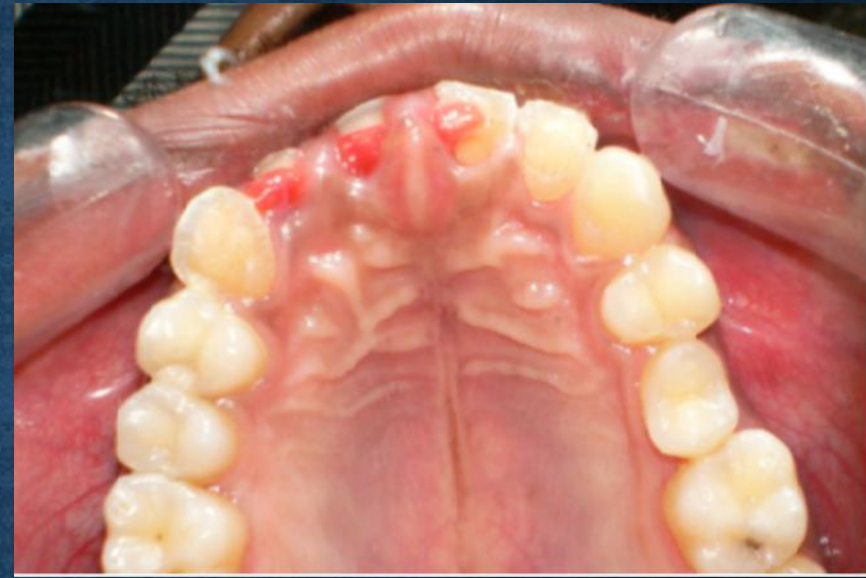

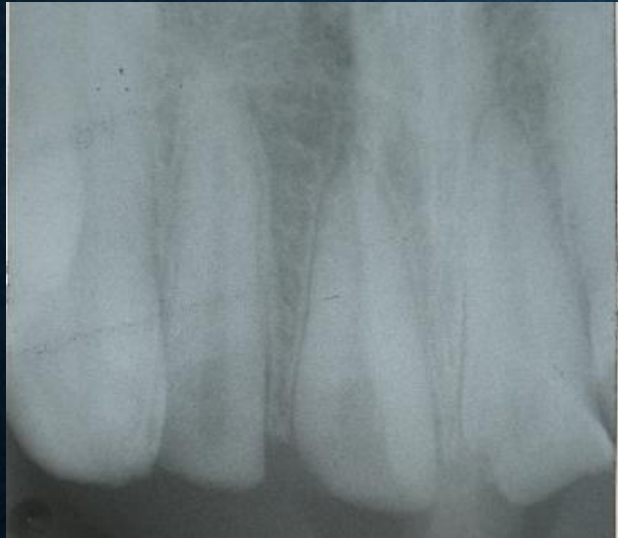

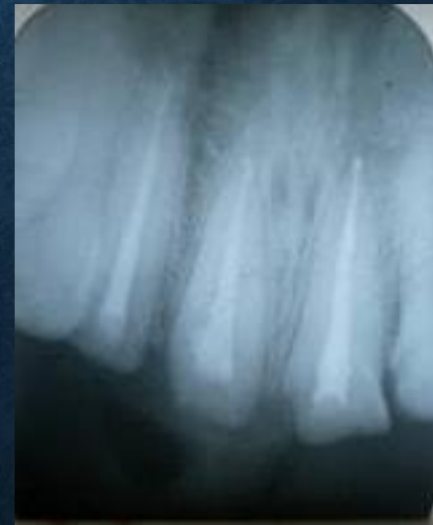

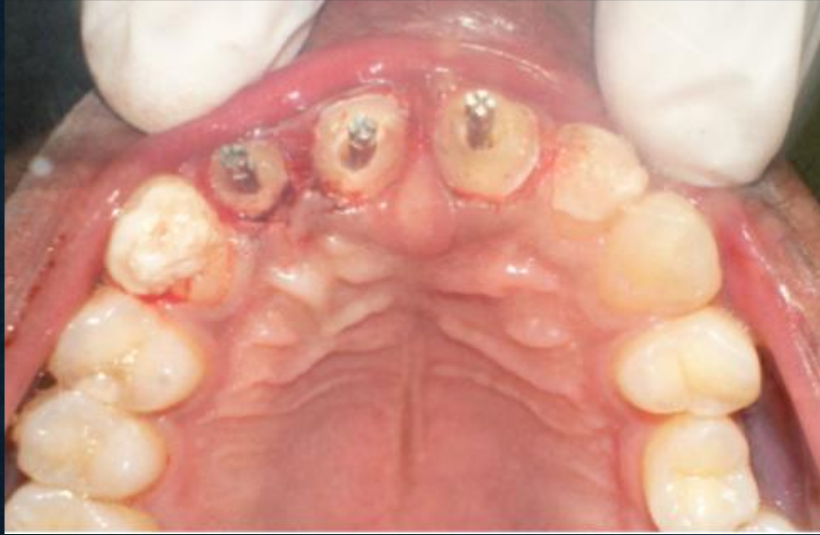

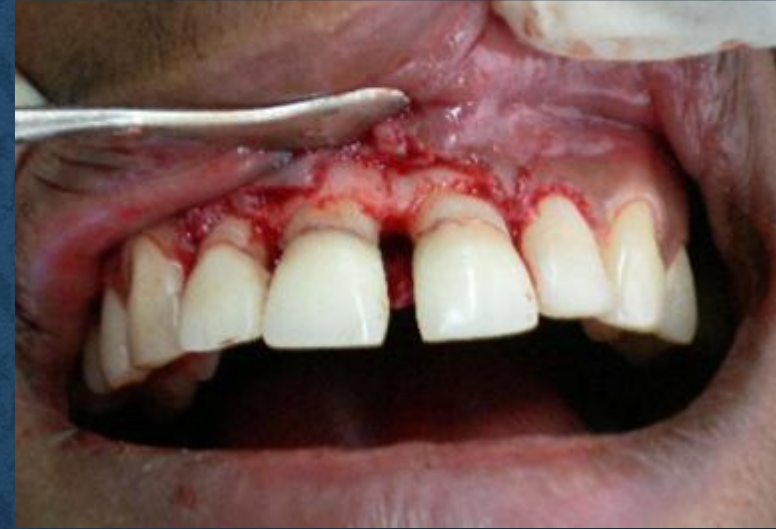

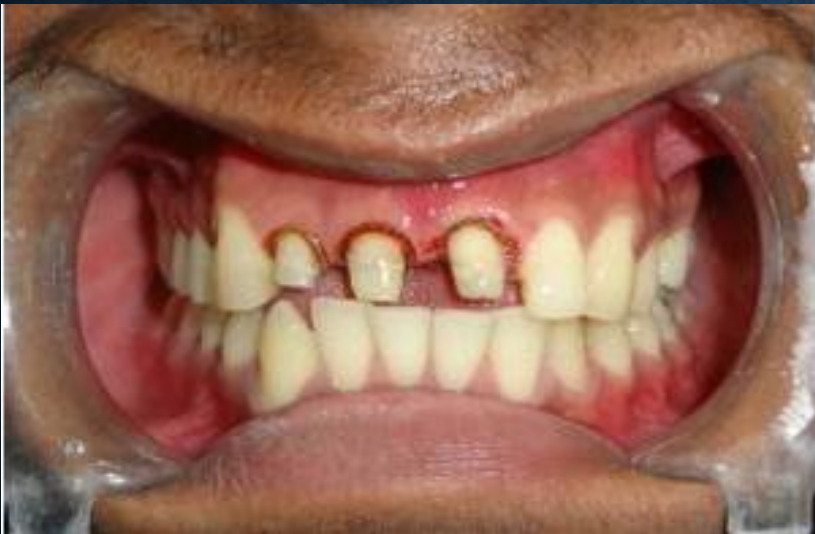

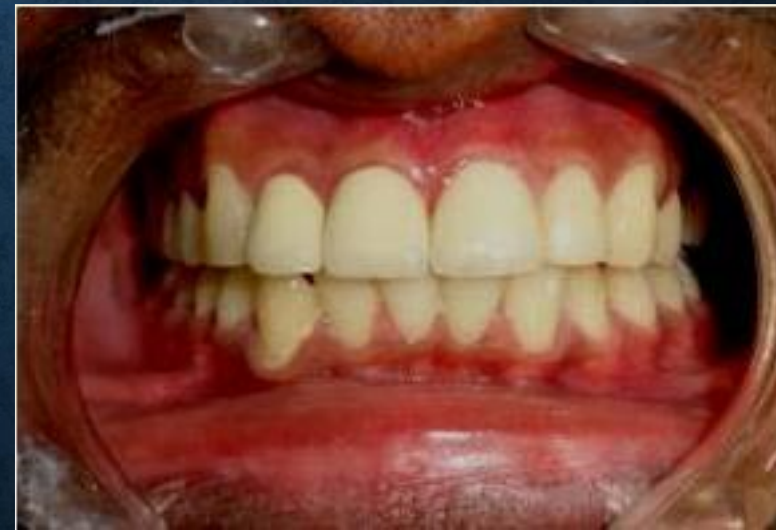

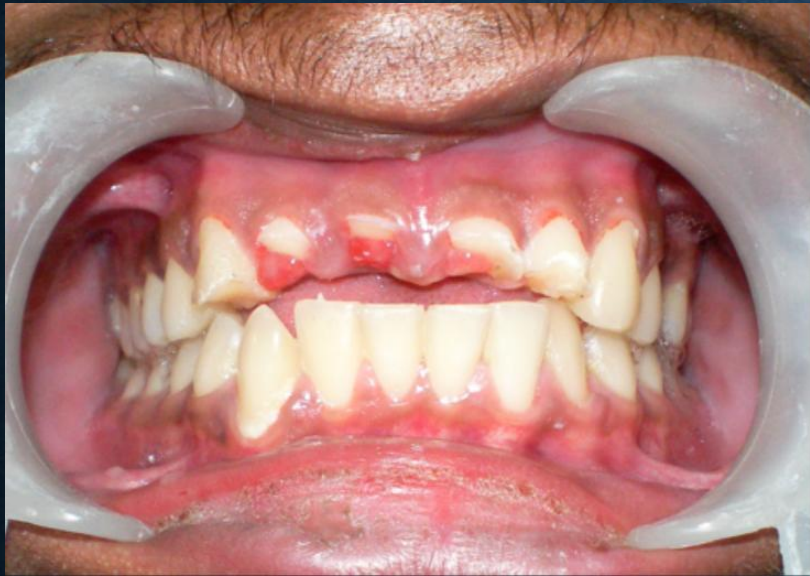

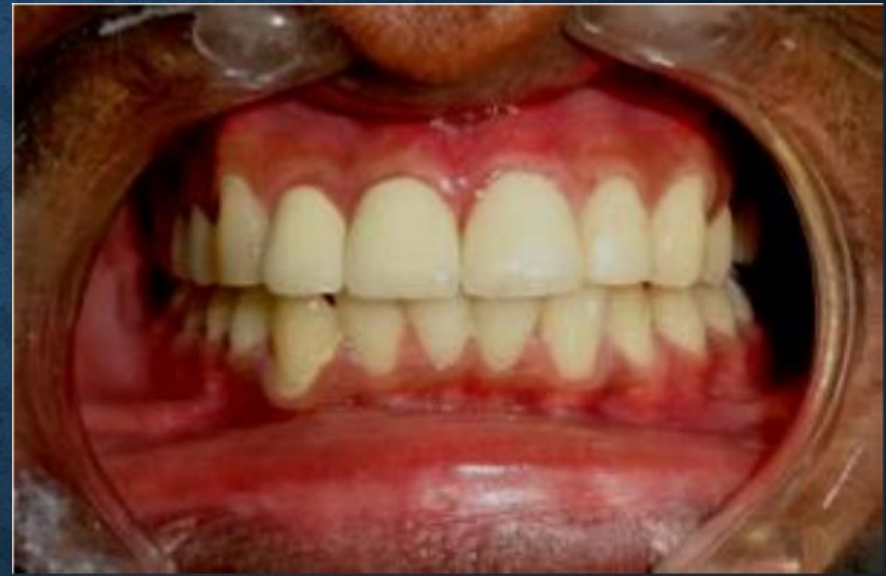

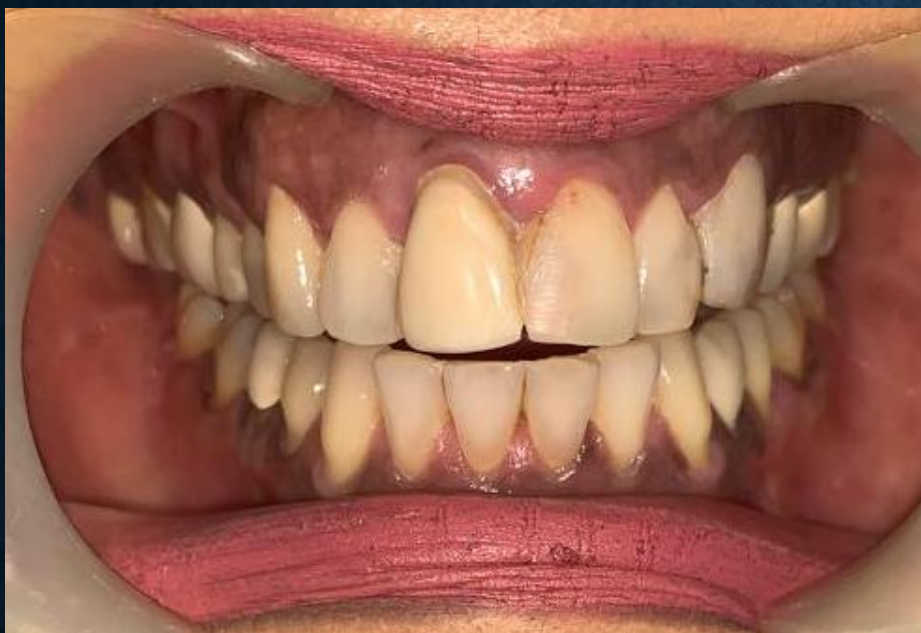

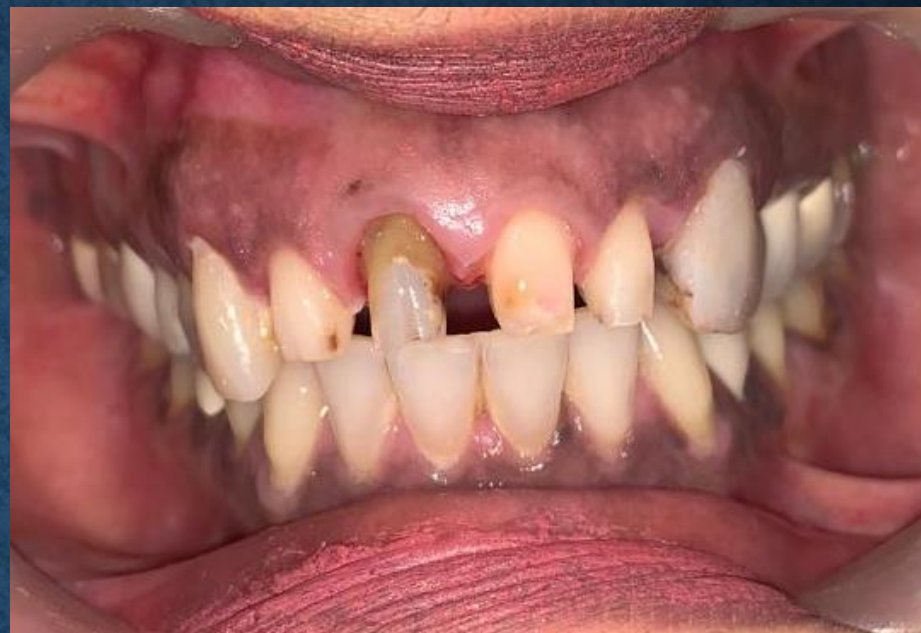

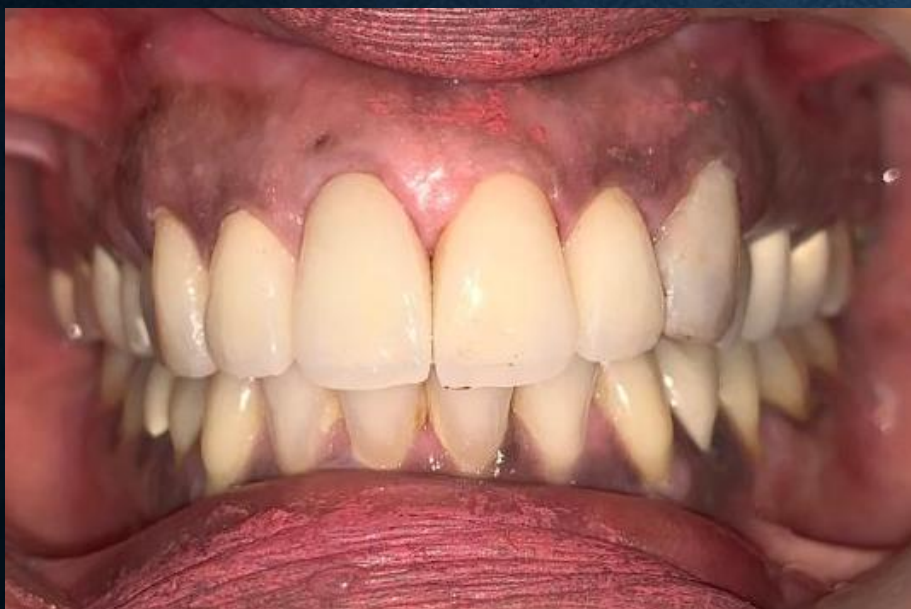

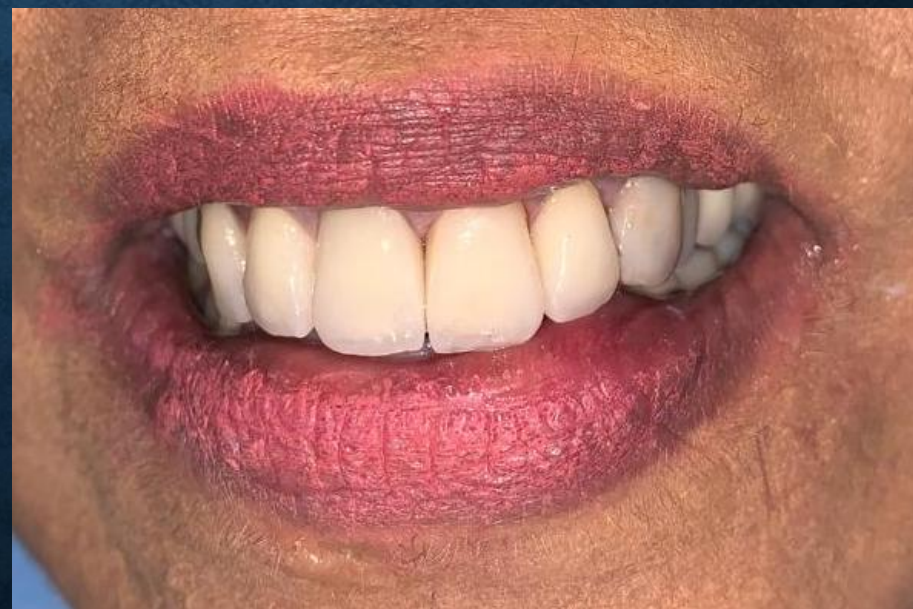

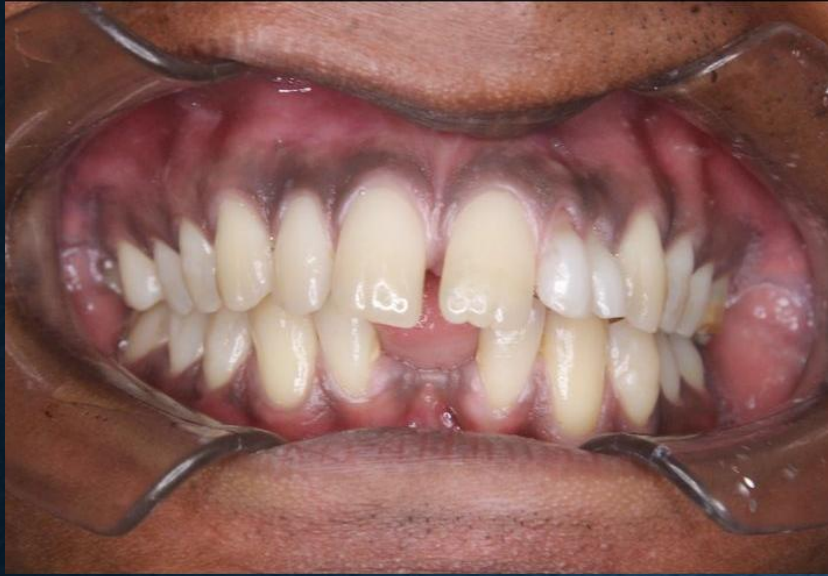

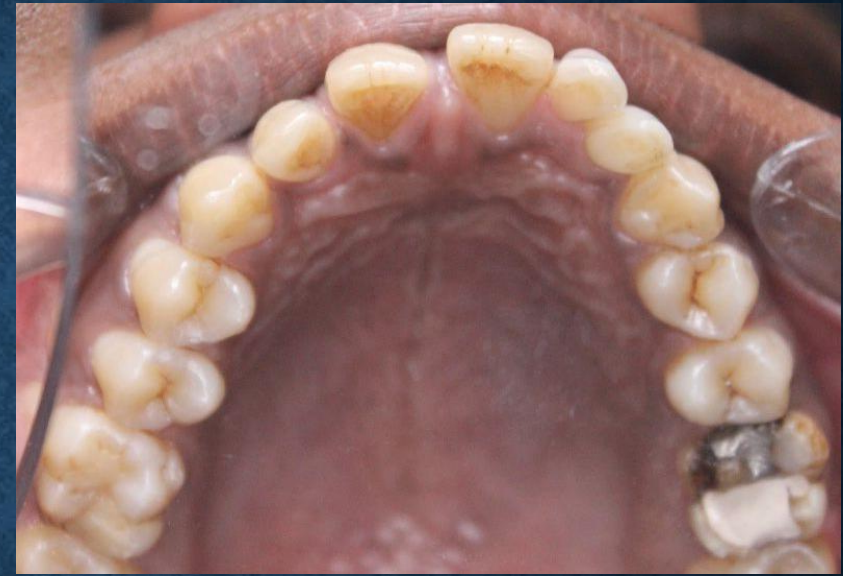

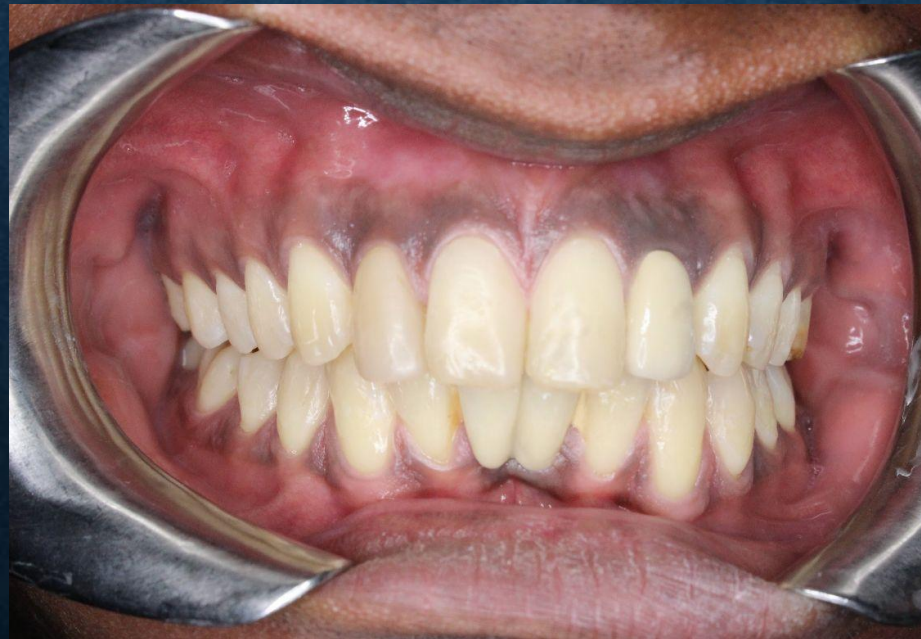

THANK YOU